Original Article

Egyptian Veterinary Medical Society of Parasitology Journal



The prevalence of the helminth parasites of stray dogs in Ismailia City

Parasitic fauna of the marine greater lizard fish

Saurida undosquamis (Richardson, 1848)

Amany M Abd El-Ghany

Parasitology Department, Faculty of Veterinary Medicine, Zagazig University, 44511, Zagazig, Egypt. amanyabdelghany13@g mail.com

Abstract:

Through examination of 125 specimens of the marine greater lizard fish Saurida undosquamis (Richardson, 1848) obtained from Zagazig fish market and its source from Gulf of Suez, the overall prevalence was 44.8%. The parasitic fauna was composed of Acanthocephala: Serrasentis sagittifer (prevalence: 12.8%), Cestoda; Oncodiscus sauridae (prevalence: 5.6%), Nematoda; Echinocephalus species larvae (prevalence: 4%), female of Philometra species (prevalence: 13.6%) and Trematoda; Lecithochirium grandiporum (prevalence: 16%) and juvenile didymozoid; Neotorticaecum (prevalence: 2.4%). The most prevalent parasitic fauna was nematodes followed by trematodes then acanthocephala and cestodes. The detected parasitic fauna was morphologically described by light microscope.

Key words: Saurida undosquamis- parasitic fauna- Serrasentis sagittifer- Oncodiscus sauridae- Lecithochirium grandiporum.

INTRODUCTION

The Red Sea is one of the major centers of global marine biodiversity which has a very rich and varied fish fauna (Galli et al., 2007). The lizard fish is a widely distributed fish in the Red Sea. One of the most important commercial and economic fish species of family Synodontidae from Gulf of Suez, Egypt is the brushtooth lizardfish Saurida undosquamis. It is a marine carnivorous fish that feeds on crustacean and planktonic invertebrates (Kadharsha et al. 2013; Manojkumar and Pavithran, 2016 and Ozyurt et al. 2017). Therefore, occurrence parasitic infection of

becomes higher in nature. Diet and feeding habits of host species are the main factors affecting the parasitic community structure. Fish parasites have various negative contributions on commercial the fisheries industry. Although studies on parasitic worms from Egyptian fish are important in controlling the impact of such parasites on fish health and fish production, relatively little is known on the parasitic fauna of fish in Egypt (Morsy et al. Abdel-Ghaffar 2012 and et al. 2013). So, the aim of this study was to determine the parasitic infections of marine greater lizard fish Saurida

undosquamis specimens collected from Zagazig fish market, Zagazig, Egypt.

MATERIAL AND METHODS

Totally 125 specimens of *Saurida undosquamis* fish were examined for different classes of parasites. Fish were purchased from Zagazig fish market and its source from Gulf of Suez, Egypt, during the period from October 2016 to May 2016. Demographic features were expressed in terms of prevalence and mean intensity according to **Bush et al.** (1997).

For Trematode and cestode: Parasites were washed with water and fixed in formalin 4%, stained with acetic acid alum carmine stain, dehydrated in ascending grades of ethyl alcohol series, cleared in clove oil and mounted in Canada balsam (Beaver et al. 1984). Meanwhile, Nematodes and acanthocephalan parasites were cleared in lacto phenol and mounted in polyvol (Kruse and Pritchard, 1982). The morphological characters were described. The parasites were identified according to Yamaguti (1963& 1971), Abu-Hakima (1985), Khalil and Kuchta et al. (2008), Santos et al. (2008), Kuchta et al. (2009), Felizardo et al. (2011), Morsy et al. (2012) and Abdel-Ghaffar et al. (2013 & 2014).

RESULTS

A total of 125 marine greater lizard fish (*S. undosquamis*) specimens were investigated for parasitic infection. Out of the examined fish, 56 fish (44.8%) were naturally infected by at least one parasite. The most prevalent parasitic fauna was nematodes (17.6%) followed by trematodes (16.8%) then acanthocephala (12.8%) and cestodes (5.6%), Table (1). Six species of parasites were recovered from the fish host, Table (2). One Acanthocephala (Serrasentis sagittifer), one Cestoda (Oncodiscus sauridae), two Nematoda (Echinocephalus species larvae, and female of *Philometra* species) and two Trematoda (Lecithochirium grandiporum and Juvenile didymozoid; Neotorticaecum) were identified as follows:

Serrasentis sagittifer (Linton, 1889) (Figure 1)

Description: the body was elongated and narrow posteriorly, measured 2.94-5.46 mm (Fig. 1A). The proboscis was long (0.56-0.90 mm), club-shaped and supported with longitudinal rows of hooks. The spineless neck followed by the trunk which is supported anteriorly with collar rows of spines then multiple incomplete rows of spines like combs (18-24 rows) on its ventral surface (Fig. 1B). In male specimens, testes were ovoid in shape, nearly equal in size (measured 0.086-0.089 mm) and tandem in position (Fig. 1C). Primordial of four pyriform cement glands were located at the posterior end of the body (Fig. 1E). Female body (Fig. 1A) was usually larger than that of the male. Vagina was surrounded by two pairs of vaginal muscles with the uterus having a conical shape (Fig. 1D).

Taxonomic summary

Type species: *Serrasentis sagittifer* (Linton, 1889).

Family: Rhadinorhynchidae Travassos 1923.

Type host: greater lizard fish (*S. undosquamis*) (Synodontidae, Richardson, 1848).

Type locality: Gulf of Suez (Red Sea), Egypt.

Type habitat and infection site: the intestine, pyloric caeca and peritoneal cavity of infected fish host.

Prevalence: 16 out of 125 specimens were found to be naturally infected (12.8%).

Oncodiscus sauridae Yamaguti, 1934 (Figure 2)

Description: scolex was fan-shaped with conspicuous apical disc. Apical disc had two semi-circular lobes (fig. 2A&B). Segments were broader than long, measured 0.27-0.31 mm long and 1.00-1.09 mm wide in mature segments and 0.41-0.43 mm long and 1.01-1.16 mm wide in gravid ones). Posterior border of segments at the middle of strobila has prominent indentation in middle, giving sides of segment appearance of wing-like expansions which overlap succeeding segment. Immature segment had tiny groups of deeply stained cells in a transverse line and measured 0.17-0.18 mm in length and 0.91-0.94 mm in width). Testes were numerous in number, confined to two lateral fields (fig. 2C). Large thinwalled cirrus sac, round or slightly oval, lied directly anterior to ovary. Ovary was transversely elongate, lobulate, immediately anterior to posterior margin of the segment. Vitellaria were numerous follicles occupied cortical parenchyma except in median fields. uterine sacs of the gravid segments was distended by massive numbers of bulge into globular eggs masses

opening medially by large round or oval uterine pores on ventral surface of segments (fig. 2D, E & F).

Taxonomic summary

Type species: *Oncodiscus sauridae* Yamaguti, 1934.

Family: Bothriocephalidae Blanchard, 1849.

Type host: greater lizard fish (*S. undosquamis*) (Synodontidae, Richardson, 1848).

Type locality: Gulf of Suez (Red Sea), Egypt.

Type habitat and infection site: the intestine of infected fish host.

Prevalence: 7 out of 125 specimens were found to be naturally infected (5.6%).

Echinocephalus species larvae (Figure 3)

Description: the body of the larvae was coiled and measured 8.54-12.87 mm long and 0.29-0.38 mm wide. The anterior end of the body had a characteristic head bulb measured 0.23-0.30 x 0.34-0.40 mm in average size, armed with 6 concentric rows of hooklets. The hooklets were sharp single-pointed tips and curved posteriorly. It had a pair of lips surrounding an elongated mouth in the center of cephalic region protruded at the anterior end (Fig. 3A), followed by a club-shape esophagus and a brownish intestine. The anal openina was subterminal and opened at the ventral surface of the posterior end (Fig. 3B).

Taxonomic summary

Type species: *Echinocephalus* species larvae Deardorff and Ko 1983.

Family: Gnathostomatidae Railliet, 1895.

Type host: greater lizard fish (*S. undosquamis*) (Synodontidae, Richardson, 1848).

Type locality: Gulf of Suez (Red Sea), Egypt.

Type habitat and infection site: larvae were found in the stomach wall, gonads, and peritoneal cavity of infected fish host.

Prevalence: 5 out of 125 specimens were found to be naturally infected (4%).

Philometra species (Figure 3)

Description: body was elongated, slender, dark brown to brownish in color. The anterior end was rounded. Body length was 11.00-55.96 mm, width 0.11-0.21 mm. Oesophagus was narrow, swollen near mouth prior to nerve ring forming a distinct muscular bulb. Ventriculus was small. Uterus occupied most space of body and filled with numerous larvae (fig. 3D). Posterior end rounded (fig. 3E).

Taxonomic summary

Type species: Philometra Costa, 1845.

Family: Philometridae Baylis & Daubney, 1926.

Type host: greater lizard fish (*S. undosquamis*) (Synodontidae Richardson, 1848).

Type locality: Gulf of Suez (Red Sea), Egypt.

Type habitat and infection site: gonads and peritoneal cavity of infected fish.

Prevalence: 17 out of 125 specimens were found to be naturally infected with female of this species (13.6%).

Lecithochirium grandiporum (Rudolphi 1819) (Figure 4)

Description: body length measured 2.35-2.60 mm with an invaginated ecsoma, and reached 2.52-2.69 mm with evaginated ecsoma. Width was 0.42- 0.75 mm at ovarian level. The oral sucker was subterminal (0.09-0.12 mm in diameter) and large circular ventral sucker projected from the body measured 0.17-0.25 and mm in diameter. Ecsoma located at the hind body was well developed. Pharynx was large, and the esophagus was short. Intestinal caeca were often inflated with anterior region and end blindly close to the base of ecsoma. The two testes (0.13-0.16 mm in diameter) were ovoid in shape located in ventral field of the body and well separated from each other. (0.14-0.22 Ovary mm in diameter) was subspherical, posttesticular and widely separated from testes by uterine loops. Uterus was long, coiled, filled with eggs. Vitellaria were two compact masses located posterior to ovary (fig. 4 A, B & C).

Taxonomic summary

Type species: *Lecithochirium grandiporum* (Rudolphi 1819)

Family: Hemiuridae, Looss 1899.

Type host: greater lizard fish (*S. undosquamis*) (Synodontidae, Richardson, 1848).

Type locality: Gulf of Suez (Red Sea), Egypt.

Type habitat and infection site: stomach of infected fish host.

Prevalence: 20 out of 125 specimens were found to be naturally infected (16%).

Neotorticaecum Kurochkin & Nikolaeva (1978) (Figure 4 D & E)

Description: body was elongated with smooth cuticle. The body length was 2.27-2.35 mm and width was 0.27-0.28 mm). The oral sucker was subterminal, followed by a muscular pharynx and a large ventral sucker, measured 0.11-0.12 mm in diameter. Oesophagus was narrow and bifurcated anterior to the ventral sucker and encircled by glandular cells (fig. 4E). Caeca chambers posterior to ventral sucker increasing in size as they reach the end of body. Excretory vesicle was saccular located posterior to caeca (fig. 4D).

Taxonomic summary

Type species: *Neotorticaecum* Kurochkin & Nikolaeva (1978)

Family: *Didymozoid*ae Monticelli, 1888

Type host: greater lizard fish (*S. undosquamis*) (Synodontidae Richardson, 1848).

Type locality: Gulf of Suez (Red Sea), Egypt.

Type habitat and infection site: muscle, intestine and peritoneal cavity of infected fish host.

Prevalence of infection: three out of 125 specimens were found to be naturally infected (2.4%).

Parasite Taxon	No. infected	Prevalence
Acanthocephala	16	12.8%
Cestoda	7	5.6%
Nematoda	22	17.6%
Trematoda	21	16.8%

Table 1: prevalence of parasitic infection of greater lizard fish (Saurida undosquamis)

Table 2: Parasitic fauna of the greater lizard fish (Saurida undosquamis).

Parasites	No. infected	Prevalence (%)	Number of parasite	Mean intensity	Site of infection
Serrasentis sagittifer	16	12.8%	22	1.34	intestine, pyloric caeca and peritoneal cavity
Oncodiscus sauridae	7	5.6%	9	1.29	intestine
Echinocephalus species larvae.	5	4%	8	1.6	Stomach wall, gonads, and peritoneal cavity.
Philometra species	17	13.6%	25	1.47	Ovary and peritoneal cavity
Lecithochirium grandiporum	20	16%	42	2.1	Stomach
Juvenile didymozoid (<i>Neotorticaecum</i>)	3	2.4%	4	1.33	muscle, intestine and peritoneal cavity

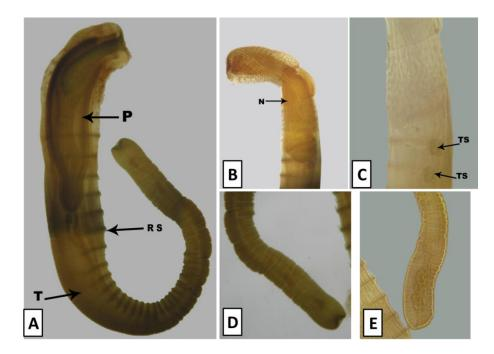

Fig. 1 Photomicrographs of the adult *S. sagittifer*. **A.** Female showing proboscis (P) and followed by trunk region (T) supplied with multiple rows of incomplete spines from its ventral surface (R S). **B.** Anterior end showing proboscis (P) and spineless neck (N) **C.** Two testes (TS). **D.** Posterior end of female. E. Posterior end of male.

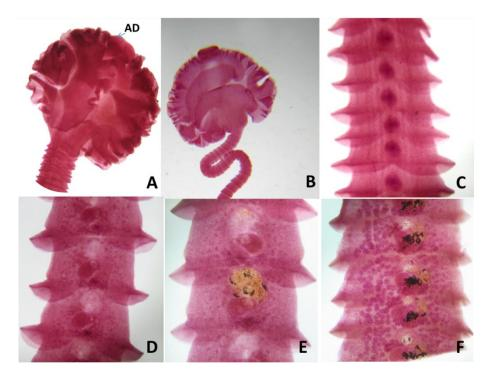

Fig. 2 Photomicrographs of *Oncodiscus sauridae*. A & B. Scolex which is fan shaped with apical discs (AD) C. immature segments. D. mature segments. E and F. gravid segments.



Fig. 3: Photomicrographs of **A.** Anterior end of *Echinocephalus* larva showing the head bulb with 6 concentric rows of hooklets. **B.** Posterior end of *Echinocephalus* larva. **C.** ovary infected with *Philometra* species (arrow) **D.** Anterior end of *Philometra* species **E.** female posterior end of *Philometra* species.

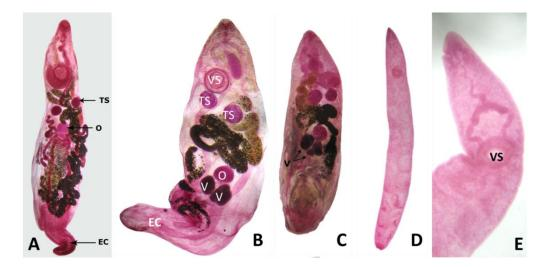

Fig. 4 Photomicrographs of **A., B. & C.** Adult worm of *Lecithochirium grandiporum* showing the different structures of the body, ventral sucker (VS), ovary (O) with its large coiled uterus and vitellaria (V), the two spherical testes (TS), and their vaginated and invaginated ecsoma (EC). **D.** *Neotorticaecum*. **E.** High magnification of the anterior end of body showing large ventral sucker (VS), narrow Oesophagus and intestinal bifurcation anterior to ventral sucker.

DISCUSSION

Parasitic fauna of One hundred and twenty five specimens of brushtooth lizard fish (*Saurida undosquamis*) fish originally caught from Gulf of Suez, Egypt was described and quantified. 56 fish (44.8%) harbored at least one parasite. Six species of parasites were recovered from the fish host namely; *Serrasentis sagittifer*, *Oncodiscus sauridae*, *Echinocephalus* species larvae, female of *Philometra* species, *Lecithochirium*

grandiporum, and Didymozoid larvae; Neotorticaecum. Different parasite species were reported from lizard fish species around the world (Khalil and Abu-Hakima, 1985; Kuchta et al., 2008; Santos et al., 2008 and Kuchta et al., 2009).In Egypt, there were also many reports of parasitic fauna from lizard fishes (Morsy et al. 2012; Abdel-Ghaffar et al. 2013 and 2014).

Parasitism by acanthocephalan is frequently seen in intestines of wild fresh water and marine water fish (Amin1987; Taraschewski, 2000 and Amin et al., 1987, 2002 & 2013). In the present study, S. sagittifer were collected from the intestine, pyloric caeca and peritoneal cavity of S. undosquamis (Richardson, 1848) with distribution frequency of 12.8%. Similarly, prevalence (13.1%) of S. sagittifer was previously recorded by Al-Zubaidy and Mhaisen (2012). Abdel-Ghaffaret al. While, (2014) showed a higher percentage (57.14%) of S. sagittifer from Sparus aurata at the coasts of the Red Sea, Hurghada City, Egypt. Morphologically, the genus Serrasentis was erected by Van Cleave, 1923. The present parasite resembled S. sagittifer previously recorded in 8% of the examined S. undosquamis fish from the Arabian Gulf by Kardousha (2005), in Thunnus tonggol from Yemeni coastal waters, by Al-Zubaidy and Mhaisen (2012).

Results of this study have revealed that out of the collected parasites, only one cestode species; *Oncodiscus sauridae* were detected from intestine of the examined fish host with a prevalence rate of 5.6%. Nearly similar prevalence rate (9%) was recorded in S. tumbil from the Indo-Pacific region. The genus O. sauridae Yamaguti, 1934 was revised by Khalil and Abu-Hakima (1985) on the basis of material collected from Saurida undosquamis (Richardson) from Kuwait Bay and Australian waters. Morphological examination of the detected cestode showed a high similarity with О. sauridae which described by Khalil and Abu-Hakima (1985), Kuchta et al. (2008) and Kuchta et al. (2009).

Most species of adult worms of fish nematodes live in the digestive system of their hosts except species of the family Philometridae which inhabit the body cavities, and gonads. Only species two of Philometra; Ρ. lateolabracis and P. tricornuta were reported from the ovary and the musculature of the caudal peduncle of S. tumbil in the Arabian Gulf (Kardousha, 1999 and Moravec & Ali, 2014). However, with respect to papers of Quiazonet al. (2008) and Moravec (2008). Ρ. lateolabracis was misidentified in the paper of Kardousha (1999) and these nematodes should be designated only as Philometra sp. Apparently, they were conspecific with the detected material. Also Parukhin (1976) reported unidentified juvenile Philometra sp. from the gonads and the body cavity of S. undosquamis. Observation of this study revealed that only female of Philometra sp. was found in the ovaries (fig. 3C) and peritoneal cavity of the infected fish with infection rate of 13.6%. This observation was in agreement with Kardousha (1999) who detected *P. lateolabracis* in 15% of examined *S. tumbil.*

Adult stage of *Echinocephalus* species were isolated from Pastinachus sephen (Forsskål, 1775), Myliobatis australis Macleay, 1881, Urogymnus asperrimus (Bloch and Schneider. Taeniura 1801), meyeni and Heterodontus portusjacksoni (Meyer, 1793) from different geographical regions (Beveridge, 1987; Brooks and Deardorff. 1988; Moravec and Justine, 2006). Larval stage of this parasite has been reported in the ray Taeniura melanospilos Bleeker, 1853 from Australian waters (Deardorff and Ko, 1983) and in S. undosquamis at the coasts of Hurghada City along the Red Sea in Egypt (Morsy et al. 2015). The detected Echinocephalus species larvae in the present investigation were morphologically identical with those described by Morsy et al. 2015 from the same fish host. Our results demonstrated that the infection rate of this larva was 4%. Higher prevalence was recorded by Al-Zubaidy, 2011 (12.9%) and Al-Zubaidy et al., 2012 (17.9%) from the stomach, body cavity, visceral and intestine organs of Abalistes stellatus in Yemen Coastal Water. In addition to, these larvae were recovered from S. undosquamis with infection rate of 19.16 % (Morsy et al. 2015).

Digenetic trematodes represent the largest group of all internal metazoan parasites as they include about 18,000 nominal species (*Cribb et al. 2001*). The members of family Hemiuridae are the most common digeneans infecting the digestive tract of marine fish, and the present isolate, *Lecithochirium*, was the most common genus within this (Shih et al. familv 2004). The recovered adult digeneans in the present study was identified as L. grandiporum according to Morsy et al. Abdel-Ghaffar et (2012) and al. S. (2013). The stomach of undosquamis specimens were found to be parasitized by the L. grandiporum with 16 % infection rate. In contrast, Abdel-Ghaffar et al. (2013) recorded a higher infection rate (41.66 %) with the same fluke from Anguilla Anguilla. In addition, Morsy et al. 2012 reported an infection rate of 37.86 % in the pyloric and middle parts of the intestine of the lizard fish (S. tumbil).

Trematodes of the family Didymozoidae Monticelli, 1888 are a very peculiar group, parasitizing the tissues and organs of fish either as larvae or adults (Kohn & Justo, 2008). Kardousha (2005) isolated didymozoid larvae from kidney of S. undosquamis. Also, Felizardo et al. (2011) reported that Paralichthys isosceles and P. patagonicus were considered as a new host for two juvenile didymozoids; Torticaecum and Neotorticaecum with a high prevalence rate in the Atlantic Ocean. This finding contradicted the present investigation which recorded lower prevalence of *Neotorticaecum* in the examined fish host. This may be attributed to difference in fish host and geographic area. The morphology of recovered Neotorticaecum the in present study was identical to those described bv Pozdnyakov and Gibson, 2008 and Felizardo et al. (2011) who stated that the main characteristic features of Neotorticaecum were the presence of

gland cells in the oesophageal region and in the caecal bifurcation. Also, (*Abdul-Salam et al., 1990*) described a larval didymozoid from the muscles of the marine fish *Nemipterus peromli* from the Arabian Gulf.

Lastly, the present study increase current knowledge regarding parasitic fauna of marine greater lizard fish *S. undosquamis* from the Gulf of Suez, Egypt.

REFERENCES

Abdel-Ghaffar,F.,Bashtar,A.R.,Mehlhorn,H.,Abdel-Gaber,R,Saleh,R.(2013):MorphologicalandmolecularcharacterizationofLecithochirium

grandiporum (Digenea: Hemiuridae) infecting the European eel *Anguilla anguilla* as a new host record in Egypt. Parasitol. Res., 112:3243-3250.

Abdel-Ghaffar, F., Morsy, K., Abdel-Gaber R., Mehlhorn H., Al Quraishy S. and Mohammed s. (2014): Prevalence, morphology, and molecular analysis of *Serrasentis sagittifer* (Acanthocephala:

Palaeacanthocephala:

Rhadinorhynchidae), a parasite of the gilthead Sea bream *Sparus aurata* (Sparidae). Parasitol. Res., 113:2445-2454. DOI 10.1007/s00436-014-3889-6.

Abdul-Salam, J., Sreelatha, B.S. and Farah, M. (1990): Surface topography and description of a larval didymozoid (Trematoda: Didiymozoidae) from the threadfin bream Nernipterusperonii. Jp. J. Parasitol., 59(4):369-374. Al-Zubaidy, A.B. (2011): Larvae of *Echinocephalus overstreeti* Deardorff and Ko, 1983 (Nematoda: Gnathostomatidae) in the Red Sea fish, *Abalistes stellaris* (Balistidae), Yemen coastal water. Journal of King Abdulaziz University, Marine Science, 22:31-43.

Al-Zubaidy, A.B. and Mhaisen, F.T. (2012): A record of two species of Acanthocephala (Echinorhynchida: Rhadinorhynchidae) from Red Sea fishes, Yemeni coastal waters. Mesopot. J. Mar. Sci., 27(1):15-28.

Al-Zubaidy, A.B. and Mhaisen, F.T. and Abker, M.A.M. (2012): Occurrence of five nematode species from some Red Sea fishes, Yemen. Mesopot. J. Mar. Sci., 27(2):140-156.

Amin, O.M. (1987): Acanthocephalanfrom lake fishes in Wisconsin: ecologyandhostrelationshipsofPomphorhynchusbulbocoli(Pomphorhynchidae).J.73(2):278-289.

Amin, O.M., Nahhas, F.H., Al-Yamani, F. and Abu-Hakima, R. (1984): On three acanthocephalan species from some Arabian Gulf fishes off the coast of Kuwait. J. Parasitol., 70:168-170.

Amin, O.M., Saoud, M.F.A. andAlkuwari,K.S.R.(2002):Neoechinorhynchusqatarensissp. n.(Acanthocephala:

Neoechinorhynchidae) from the bluebarred flame parrot fish, *Scarus ghobban* Forsskal, 1775, in Qatari waters of the Arabian Gulf. Parasitol. Int., 51(2):171-176.

Amin, O.M., Evans, P., Heckmann, R.A. and El-Naggar, A.M. (2013): The description of *Mediorhynchus africanus* n. sp. (Acanthocephala: Gigantorhynchidae) from galliform birds in Africa. Parasitol Res., 112(8):2897-2906.

Beaver, P.C., Jung, R.C. and Cupp, E.W. (1984): Clinical parasitology 9th edition. Philadelphia: Lea and Febiger.

Beveridge, I. (1987): Echinocephalus overstreeti Deardorff & Ko, 1983 (Nematoda: Gnathostomatoidea) from elasmobranchs and molluscs in South Australia. Trans. R. Soc. S. Aust.,111:79-92.

Brook, D.R. and Deardorff, T.L. (1988): Rhinebothrium devaneyi n. sp. (Eucestoda: Tetraphyllidea) and Echinocephalus overstreeti Deardorff 1983 and Ko. (Nematoda: Gnathostomatidae) in a thorny back Urogymnus asperrimus, rav. from Enewetak Atoll, with phylogenetic analysis of both species groups. J. Parasitol., 74:459-465.

Bush, A.O., Lafferty, K.D., Lotz, J.M. and Shostak, W. (1997): Parasitology meets ecology on its own terms: Margolis *et al.* revisited. The Journal of Parasitology, 83(4):575-583.

Cribb, T.H., Bray, R.A., Littlewood, D.T.J., Pichelin, S.P. and Herniou, (2001): E.A. The Digenea. In: Littlewood RA DTJ, Bray (eds) of Interrelationships the Platyhelminthes. Taylor and Francis, London, pp 168-185.

Deardorff, T.L. and Ko, R.C. (1983): *Echinocephalus overstreeti* sp. n. (Nematoda, Gnathostomatidae) in the Stingray, *Taeniura melanopilos* Bleeker, from the Marquesas Islands, with commentson *E. sinensis* Ko, 1975. Proc. Helminthol. Soc. Wash., 50(2):285-293.

Felizardo, N.N., Just, M.C., Knoff, M., Fonseca, M.C., Pinto, R.M. and Gomes. D.C. (2011): Juvenile didymozoids of the types, Torticaecum and Neotorticaecum (Didymozoidae: Digenea), from new marine fish hosts (Pisces: Teleostei) in the neotropical of Brazil. J Helminthol., region 85(3):270-5. doi: 10.1017/S0022149X10000507.

Galli, P., Benzoni, F., Strona, G., Stefani, F. and Kritsky, D.C. (2007): Monogenoidean parasites of fishes associated with coral reefs in the Ras Mohammed National Park, Egypt: Preliminary results. Helminthologia, 44(2):76-79.

Kadharsha, K., Mohanchander, P., Lyla, P.S. and Khan, S.A. (2013): Feeding and reproductive biology of *Saurida undosquamis* (Richardson, 1848) from Parangipettai coast, Southeast coast of India. Pak. J. Biol. Sci., 16(22):1479-87.

Kardousha, M.M. (1999): The first record of *Philometra lateolabracis* Yamaguti, 1935 [sic] (Nematoda: Spirurida; Philometridae) from teleost fishes of the Arabian Gulf. Qatar University Science Journal, 18:131-136.

Kardousha, M.M. (2005): Helminth Parasite Larvae collected from Arabian Gulf fish. IV. Description of 4 larvae including two metacercariae, one didymozoid and one acanthocephalan. Arab Gulf Journal of Scientific Research, 23:23-27. Khalil, L.F. and Abu-Hakima, R. (1985): *Oncodiscus sauridae* Yamaguti, 1934 from *Saurida undosquamis* in Kuwait and a revision of the genus *Oncodiscus* (Cestoda: Bothriocephalidae). Journal of Natural History, 19:783-790.

Kohn, A. and Justo, M.C.N. (2008): Didymocystis lamotheargumedoi n. sp. (Digenea: Didymozoidae) a parasite of three species of scombrid fish. Revista Mexicana de Biodiversidad, 79:9S-14S.

Kruse, G.O.W. and Pritchard, M.H. (1982): The collection and preservation of animal parasites. Univ, Nebraska, Lincoln and London, pp 141.

Kuchta, R., Scholz, T. and Bray, R.A. (2008): Revision of the order Bothriocephalidea Kuchta. Scholz. Brabec & Bray 2008 (Eucestoda) with amended generic diagnosis and key to families and genera. Systematic Parasitology, 71:81-136.

Kuchta, R., Scholz, T., Vlckova, R., Řiha, M., Walter, T., Yuniars, A.T. and Palm, H.W. (2009): Revision of tapeworms (Cestoda: Bothriocephalidea) from lizardfish (Saurida: Synodontidae) from the Indo-Pacific region. Zootaxa, 1977:55-67.

Manojkumar, P.P. and Pavithran, P.P. (2016): Diet and feeding habits of *Saurida tumbil* (Bloch, 1795) from northern Kerala, south-west coast of India. Indian J. Fish., 63(4): 41-47. DOI: 10.21077/ijf.2016.63.4.60208-07

Moravec, F. (2008): Systematic status of *Philometra jordanoi* (López-Neyra, 1951) and some other congeneric species previously identified as *Philometra lateolabracis* (Yamaguti, 1935) (Nematoda: Philometridae). Folia Parasitologica, 55:159-160.

Moravec, F., and Ali, A.H. (2014): Additional observations on *Philometra* spp. (Nematoda: Philometridae) in marine fishes off Iraq, with the description of two new species. Syst. Parasitol., 87:259–271. DOI 10.1007/s11230-014-9475-6.

Moravec, F. and Justine J.L. (2006): Three nematode species from elasmobranchs off New Caledonia. Syst. Parasitol., 64:131–145

Morsy, K., Bashtar, A., Abdel-Ghaffar, F. and Baksh, W. (2012): First record of *Lecithochirium grandiporum* (Digenea: Hemiuridae) infecting the lizard fish *Saurida tumbil* from the Red Sea. Parasitol. Res., 111:2339–2344. DOI 10.1007/s00436-012-3111-7.

Morsy, K., Bashtar, A., Mostafa, N., El Deeb, S. and Thabet, S. (2015): New host records of three juvenile nematodes in Egypt: Anisakis sp. (Type Hysterothylacium patagonense II), (Anisakidae), Echinocephalus and overstreeti (Gnathostomatidae) from the greater lizard fish Saurida undosquamis of the Red Sea. Parasitol. 114:1119–1128. Res.. DOI 10.1007/s00436-014-4285-y.

Ozyurt, C.E., Yesilcimen, H.O., Mavruk, S., Kiyaga, V.B. and Perker, M. (2017): Assessment of Some of the Feeding Aspects and Reproduction of S. undosquamis Distributed in the Iskenderun Bay. Turkish Journal of Fisheries and Aquatic Sciences, 17: 51-60. **Parukhin, A.M. (1976):** [Parasitic worms of commercial fishes of the southern seas.] Kiev: NaukovaDumka, 183 pp. (in Russian).

Pozdnyakov, S.E. and Gibson, D.I. (2008) Family Didymozoidae Monticelli, 1888. Chapter 65, pp. 631–734.

Quiazon, K.M.A., Yoshinaga, T. and Ogawa, K. (2008): Taxonomical study into two new species of *Philometra* (Nematoda: Philometridae) previously identified as *Philometra lateolabracis* (Yamaguti, 1935). Folia Parasitologica, 55:29-41.

Santos, C.P., Gibson, D.I., Tavares, L.E.R. and Luque, J.L. (2008): Checklist of Acanthocephala associated with the fishes of Brazil. Zootaxa, 1938:1-22. Shih, H.H., Liu, W. and Zhao, Z.Q. (2004): Digenean fauna in marine fishes from Taiwanese water with the description of a new species. *Lecithochirium tetraorchis* sp. nov. Zool. Stud., 43(4):671-676.

Taraschewski,H.(2000):Host-parasiteinteractionsinAcanthocephala:Amorphologicalapproach.AdvancesinParasitology,46:1-179.

Yamaguti, S. (1963): Systema Helminthum, vol. 5. Acanthocephala. Wiley Interscience, New York and London, p 423.

Yamaguti, S. (1971) Synopsis of digenetic trematodes of vertebrates.Vol. 1.Keigaku, Tokyo.

الملخص العربى

طفيليات أسماك المكرونة البلدى

د/ أمانى محمد عبد الغنى

قسم الطفيليات - كلية الطب البيطرى-جامعة الزقازيق.

تم فحص عدد ١٢٥ عينة من أسماك المكرونة البلدى (الواردة من خليج السويس – البحر الأحمر) وقد بلغت نسبة الأصابة الكلية لتواجد الأنواع المختلفة من الطفيليات ٤٤.4% . واظهرت النتائج ان أكثر الطفيليات تواجدا هى الديدان الأسطوانية تليها المفلطحة ثم الديدان ذات الرأس شوكية والديدان الشريطية. أسفرت هذه الدراسة على عزل وتصنيف ستة أنواع مختلفة من الطفيليات التى تتمثل فى نوع من الديدان ذات الرأس شوكية ونوع من الديدان الشريطية ونوعين من الديدان الأسطوانية بالاضافة إلى نوعين من الديدان المفلطحة. بلغت نسبة الاصابة بطفيل سيراسينتنس ساجيتيفير و ونكوديكتس سواريدى و يرقات الاكينوسيفالس وانثى فيلوميترا وليثيثوكيريم جرانديبورم ونيوتورتيسيكم ١٢٨. و ٢.٥% و ٤% و ١٣٠٢% و ١٦% و ٤.٢% على التوالى . شملت هذه الدراسة وصفا تفصيليا بإستخدام الميكروسكوب الضوئى لإظهار التراكيب الداخلية والخارجية لجميع الطفيليات المعزولة.