**Original Article** 

Egyptian Veterinary Medical Society of Parasitology Journal



# Efficacy of allicin oil and diclazuril on broiler chickens: Effect on caecal coccidiosis and caecal tissue antioxidant

Amany M. Abd El-Ghany<sup>a,\*</sup>, Hosney A. Ibrahim<sup>b</sup>, Samah W. M. Hassan<sup>b</sup> and Azza A. A. Galal<sup>b</sup>

<sup>a</sup>Parasitology Department, Faculty of Veterinary Medicine, Zagazig 44511. University, Zagazig, Egypt. <sup>b</sup>Department of Pharmacology, Faculty of Veterinary Medicine. Zagazig University. Zagazig 44511, Egypt. \*Corresponding author: Amany M. Abd El-Ghany Parasitology Department, Faculty of Veterinary Medicine, Zagazig University, Z agazig 44519 Sharkia , Egypt. E-mail: amanvabdelghanv13 @gmail.com Tel.: +201221228820.

#### Abstract:

The impact of anti-coccidial agents; allicin oil and diclazuril, on growth and mortality rates, lesion scores, oocyst output, histopathology, and caecal tissue antioxidant/oxidant status on caecal coccidiosis in broiler chicks was studied. 160 one-day old, unsexed Cobb breed broiler chicks; were divided into 8 equal groups (20 each). Group 1: negative control. Group 2: positive control (infected orally with field strain of Eimeria species sporulated oocysts (1×10<sup>5</sup>/ml)/bird on the 14<sup>th</sup> day of age. Group 3: Infected and treated with 1 ml/L tween 80 in drinking water from the first day of appearance of bloody diarrhea for 5 successive days. Group 4: Infected and treated with allicin oil on feed from 1<sup>st</sup> day of age at a dose of 30ml/ton feed. Group 5: Infected and treated with diclazuril on feed from 1<sup>st</sup> day of age at a dose of 1ppm. Group 6: Infected and treated with allicin oil in drinking water at a dose of 1ml/10L from first day of appearance of bloody diarrhea for 5 successive days. Group 7: Infected and treated with diclazuril in drinking water at a dose of 0.5ml/L from first day of appearance of bloody diarrhea for 5 successive days. Group 8: Infected and treated with dicalzuril plus allicin oil in drinking water at the same doses for 5 successive days. On the 7th and 12th days PI, infected chicks fed allicin oil or diclazuril showed a significant (p<0.05) reduction in lesion scoring before returning to normal on the 17<sup>th</sup> day PI. Infected chicks treated with therapeutic doses of allicin oil or with diclazuril induced a significant decrease of lesion scores than the positive group only. Group 8 was able to induce more reduction of lesion scores compared with other experimental groups. On the 7<sup>th</sup> day PI, CAT enzyme activity and MDA concentration increased in all infected groups when compared to negative one whereas on 12<sup>th</sup> and 17<sup>th</sup> day PI, all treatment protocols induced a decrease when compared to infected non-treated groups. All treatment protocols showed an elevation in SOD enzyme activity when compared to non-treated.

**Key words:** *Eimeria*; Allicin; oocyst shedding; lesion score; Diclazuril.

#### INTRODUCTION

The poultry industry is one of the world's most important food sources. Chicken meat is a good source of animal proteins and lipids, as well as a organic variety of and inorganic compounds (Bogosavljevic-Boskovic et al., 2010). The market for chicken rapidly expanding. meat is with production increasing rapidly over time (Faostat, 2014).

Coccidiosis is a parasitic disease of the intestinal tract of animals caused by single-cell protozoa of genus Eimeria. organisms Coccidian can infect humans, birds, and livestock, as they are usually species-specific (Oluyemi and Roberts, 2000). t is a significant disease problem in the poultry industry because it causes extensive destruction of the intestinal epithelium, resulting in decreased food efficiency and body weight gain, as well as a temporary decrease in egg production (Min et al., 2004 and Dalloul and Lillehoj, 2005). It causes a significant economic loss in the poultry industry (Shirley, 1995).

Coccidiostats are the main method of preventing coccidiosis, but their widespread use and misuse have resulted in the emergence of strains of Eimeria species that are resistant to the majority of the available anti-coccidials (Williams, 2002). The emergence of drug-resistant coccidian species has stimulated the search for alternative control methods or new drugs. However, this raises the cost of poultry products. So, the finding of natural replacer which improves the growth with prophylactic and curative effect against coccidiosis and without health hazard to human being is worthy **(Youn** and Noh, 2001).

Searching for the alternatives of anti-coccidial drugs to control coccidiosis is an important field of study production (Arczewskapoultry in Włosek and Swiatkiewicz, 2015). The investigation of herbal materials as anticoccidial remedies holds promise as an alternative in the control of coccidiosis. as well as potentially lowering food production costs in various countries (Mishra et al., 2011; Hartady et al. 2021). Allicin (diallyl thio-sulfinate), which is formed naturally during the crushing of garlic cloves, is responsible for the characteristic pungent smell of garlic as well as the various biological activities (Lawson and Bauer, 1998). Allicin has a variety of biological activities, including anti-bacterial, antifungal, and anti-parasitic properties. Furthermore, it lowers serum triglyceride cholesterol and levels (Agarwal, 1996 and Weber et al., 1992). So, this work was designed to compare the in-vivo efficacy of allicin oil as an anti-coccidial agent in broiler chickens to diclazuril (standard anticoccidial agent). Furthermore, the anticoccidial synergistic effect of allicin oil and diclazuril was investigated. This assessment was based on clinical signs, mortality rates, parasitological criteria such as oocyst shedding, and the presence of pathognomic lesion. Catalase (CAT), malondialdehyde concentration (MDA), and tissue superoxide dismutase (SOD) levels were also measured to assess the antioxidant/oxidant status of caecal tissue.

## MATERIAL AND METHODS

#### Drugs:

Diclazuril: Powder feed additive (Diclomix 0.2% ®) (Pharma-Swede Company, Cairo, Egypt). The recommended therapeutic dose is 1ppm the feed along the on experimental period according to Pharma-Swede Co.

Diclazuril: Oral solution form (Diclosol 1% (Pharma-Swede Company, Cairo, Egypt). The recommended therapeutic dose is 0.5 ml/L in the drinking water at a concentration of 5 ppm for 5 successive days according to Pharma-Swede Co.

Allicin oil (Allicin ®). Oral solution form (Inhiurusin Biotich Company, Shanghai, China). The recommended therapeutic dose: 1ml /10L in drinking water for 5 successive days and 30 ml/ton feed according to Inhiurusin Biotich Co.

#### Experimental birds:

hundred One and sixty apparently healthy. one-day old, unsexed broiler chicks of a commercial breed (Cobb breed) were used. They were provided by El-wady Poultry Company, Cairo, Egypt. The chicks were housed in a consistent, sanitary environment after being well cleaned and disinfected, and they were fed a meal that had been artificially prepared without the use of antibiotics, anticoccidial medications, or chemical additions. Tap drinking water was ad-libitum throughout offered the experimental period (five successive weeks). The chicks were raised on the floor in separate units with bedding made of 2 inches of freshly chopped wood shavings. On the first week, the temperature was set at 32°C, then it dropped 2°C every week after that. Daily optimal lighting was supplied throughout the investigation. Prophylactic routine medication and vaccination programs were used to protect against bacterial and viral diseases.

#### Eimeria strain:

The caecum of naturally infected chicks that died to clinical caecal coccidiosis was used to isolate the coccidial oocysts of Eimeria species. Identification of the species was based on the clinical signs, post mortem lesions, site of colonization and oocyst morphology as described by Thienpont al. (1979). Sieving et and sedimentation techniques were used to separate the isolated oocysts (Conway and McKenzie (1991). The collected oocysts were allowed to sporulate in a 2.5% potassium dichromate solution at room temperature. The sporulated Eimeria oocysts were purified from debris and concentrated using the sugar floatation method then washed by distilled water three times then the count was adjusted to 1×10<sup>5</sup> sporulated oocysts per 1ml using the Mc-Master technique as described by Soulsby (1982). The collected field strains of sporulated Eimeria oocysts were kept at Parasitology Department, Faculty of Veterinary Medicine, Zagazig University until their use in-vivo studies.

#### Experimental design:

One-day old, unsexed Cobb chicks were used. Chicks were leg banded and individually weighed. The chicks were divided into eight equal

groups; 20 chicks each. Birds in groups (negative control) and group 2 1 (positive control) served as untreated controls throughout the experiment. Group 3 was provided with tween 80 in the drinking water (at a dose of 1ml/L from 21st day of age for 5 successive days). Group 4 was treated with allicin oil which properly mixed with feed at concentration of 30 ml/ ton feed (according to the company instruction) from 1<sup>st</sup> day of age till the end of experiment). Group 5 was treated with diclazuril on feed (at a dose of 1ppm on feed from 1<sup>st</sup>day of age till the end of the experiment). Group 6 was treated with allicin oil in the drinking water (at a dose of 1ml /10L from 21st day of age for 5 successive days). Group 7 was treated with diclazuril in the drinking water (at a dose of 0.5 ml /1L from 21st day of age for 5 successive days). Group 8 was treated with allicin oil and diclazuril in the drinking water (at the same doses from 21<sup>st</sup> day of age for 5 successive days). On day 14, birds in groups from 2-8 were orally infected with 1×10<sup>5</sup>/ml sporulated Eimeria species oocysts. Throughout the experimental period (five weeks), the clinical symptoms and mortality rate were monitored and documented on a daily basis.

#### **Growth Performance criteria:**

Body weight (BW) and weight gain (BWG) values were measured weekly.

#### Parasitological criteria:

#### Faecal oocyst output

Faecal droppings were daily collected from the birds in each group beginning on the fifth post-infection (PI)

day and continuing until the end of the treatment. The oocysts were counted in one gram (g) of faecal matter and expressed as the number of oocysts per gram of wet faeces (oocysts per gram [OPG]) using the Mc-Master counting chamber, as described by **Soulsby (1982) and Pirali-kheirabadi et al., (2008).** After medication, OPG was calculated on days 5, 12 and 17 DPI and their average was calculated.

#### Lesion scoring

Five chicks from each group randomly selected then were slaughtered and the lesions in the caecum were macroscopically described and scored based on the method of Johnson and Reid (1970) and Conway and McKenzie (1991) at day 7<sup>th</sup>, 12<sup>th</sup> and 17<sup>th</sup> PI (21<sup>st</sup>, 26<sup>th</sup>, and 31<sup>st</sup> day old age). Generally, caecal lesions were ranked from 0 (normal) to (severe lesion) based 4 on the macroscopical appearance of the intestine.

# Evaluation of anti-oxidant/ oxidant status of caecal tissue:

Preparation of tissue homogenate was done by washing the caecal tissue pieces in phosphate buffered saline (PBS); pH 7.2. The tissues were homogenized in 5-10 ml cold buffer (1mM EDTA) per gram tissue and then centrifuged at 4,000 rpm for 15 min. at 4 °C. Then the supernatants were separated and preserved at -80°C and used for measuring the levels of CAT, MDA and SOD concentration. Tissue catalase level was measured colorimetrically using the method applied by Aebi (1984). malondialdehyde Tissue

. EVMPS 2021; 17:146-168

(MDA) concentration measured colorimetrically following the method Satoh (1978). applied by While. superoxide dismutase test kit (Biodiagnostic kit) was used to measure the tissue SOD level in accordance with the procedure outlined by Nishikimi et al (1972).

#### Histopathological examination:

Caecal tissue pieces (2cm) were freshly collected, washed in phosphate buffered saline (PBS); pH 7.2 and fixed in 10% neutral buffered formalin and processed for embedding in paraffin using alcohol as a drying agent and xylene as a clarifying agent. A microtome was used to cut sections of 5  $\mu$ m, which were then mounted on glass slides, de-waxed in xylene, and stained with H&E **(Luna 1968).** 

#### Statistical analysis:

The data subjected to one-way analysis of variation (ANOVA) using SPSS version 22 to compare between means and subsequent Duncan's multiple range test **(Duncan, 1955)**. The results were presented as mean  $\pm$ standard error (SE) and the probability values of less than 0.05 (P <0.05) were considered as significant level for all statistical analysis.

#### RESULTS

# Efficacy of allicin oil and /or diclazuril

Chicks of the negative control group (non-infected non- treated) were healthy and displayed no symptoms throughout the experiment. While, chicks of the infected control group showed decreased appetite, dullness, depression, weight loss, diarrhea and bloody tinged droppings appeared on 5<sup>th</sup> day post infection.

Infected chicks received feed containing allicin oil or diclazuril showed less severe signs reddish with droppings from the 5<sup>th</sup> dav post infection. Whereas, those treated with diclazuril and/or allicin oil orally for 5 successive days showed gradual improvement in clinical symptoms and cessation of blood in their droppings till complete clinical regeneration at the end of the first week from treatment.

#### Effect on the mortality rate

There were four cases of mortality (20%) in both; the infected control group and the infected group treated with tween 80. While, infected group treated either with allicin oil or diclazuril orally for 5 successive days revealed two cases of mortality (10%) on 4<sup>th</sup> day post infection. In the other groups: there was no mortality (noninfected non-treated. allicin oil prophylactically treated chicks. diclazuril prophylactically treated chicks and infected treated with combination of allicin oil and diclazuril).

# Effects on growth performance parameters (Figs. 1&2)

On the third, fourth, and fifth weeks of age, broiler chicks infected with Eimeria species field strain (group significant 2&3) had а (p<0.05) decrease in both body weight and BWG when compared to non-infected non-treated control group .While, All treatment protocols of infected chicks induced a significant (p<0.05) increase in both average body weight and BWG when compared to infected non-treated groups (2, 3) on 3<sup>rd</sup>, 4<sup>th</sup> and 5<sup>th</sup> week of age.

On the 3<sup>rd</sup>, 4<sup>th</sup> and 5<sup>th</sup> week of age the infected group treated with a combination of allicin oil and diclazuril in the drinking water for 5 successive days displayed a significant (p<0.05) increase in both average body weight and BWG when compared with other groups.

The infected group which fed on allicin oil supplemented diet from 1<sup>st</sup> day of the experiment (group 4) showed a significant (p<0.05) increase in both average body weight and BWG when compared with 5<sup>th</sup>, 6<sup>th</sup> and 7<sup>th</sup> groups on post infection period.

# Effect of administration of allicin oil and/or diclazuril on the oocysts output (Table 1)

On the 7<sup>th</sup> day post infection, chicks in the 4<sup>th</sup> and 5<sup>th</sup> group showed a significant decrease (p<0.05) in oocysts output when compared with other infected groups (Fig. 3).

On the 12<sup>th</sup> day post infection, a significant (p<0.05) decrease in the oocysts output observed in the infected chicks which received allicin oil on diet from 1<sup>st</sup> day of the experiment (group 4), the infected chicks which received diclazuril on diet from 1st day of the experiment (group 5); and the infected group treated with combination of allicin oil and diclazuril in drinking water for 5 successive days (group 8) when compared with the other treated groups (Fig. 3).

On the 17<sup>th</sup> day post infection, a significant (p<0.05) decrease in the oocysts output showed in the infected

group treated with allicin oil and diclazuril combination in drinking water for 5 successive days (group 8) when compared with the other treated groups (Fig. 3).

## Effect on lesion scoring (Table 2)

The surviving birds were euthanized at the end of the experiment and the lesion scores were evaluated immediately as presented in Fig. (4). on the 12<sup>th</sup> day post infection, all treatment protocols of infected chicks, except the group 6, induced a significant (p<0.05) reduction in the lesion scoring when compared with infected non treated groups (2 and 3). Whereas, on the 17th day post infection all treatment protocols of infected chicks showed a significant (p<0.05) decrease in the lesion scoring when compared with infected non-treated groups (2 and 3).

Effect of administration of allicin oil and/or diclazuril on caecal oxidant/antioxidant status of broiler chicks experimentally infected with caecal coccidiosis

#### Effect on catalase enzyme activity

On the 12<sup>th</sup> and 17<sup>th</sup> days post infection, all treatment protocols of infected chicks showed a significant (p<0.05) reduction in the caecal homogenate CAT when compared with the infected non-treated groups (2 and 3). Non-significant difference in the caecal homogenate CAT was noticed between the infected group that treated with a combination of allicin oil and diclazuril in drinking water for 5 successive days and negative control group on 17<sup>th</sup> day post infection Fig. (5).

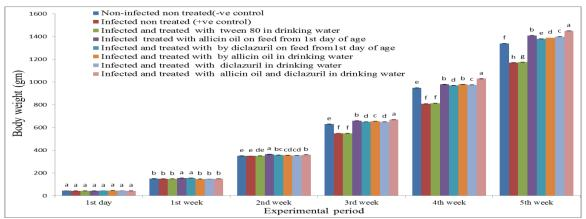

Means with d different superscripts letters in the same columns are significantly different at (P <0.05) level.

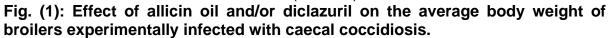

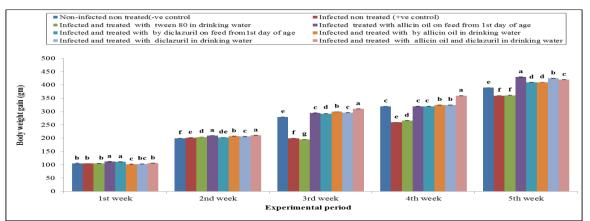

Means with d different superscripts letters in the same columns are significantly different at (P <0.05) level.

Fig. (2): Effect of allicin oil and/or diclazuril on the body weight gain of broilers experimentally infected with caecal coccidiosis.

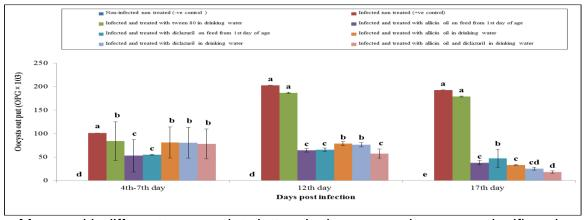

Means with different superscripts letters in the same columns are significantly different at (P <0.05) level.

Fig. (3): Effect of administration of allicin oil and/or diclazuril on the Oocysts output (OPG×10<sup>3</sup>) of broilers experimentally infected with caecal coccidiosis.

Table (1): Effect of administration of allicin oil and/or diclazuril on the oocysts output of broilers experimentally infected with caecal coccidiosis. (Mean  $\pm$  SE) (n=5).

Groups	Oocysts output (OPG × 10 <sup>3</sup> )		
	Days post infection		
	4 <sup>th</sup> -7 <sup>th</sup> day	12 <sup>th</sup> day	17 <sup>th</sup> day
1-Non-infected non-treated (-ve control)	0.00±0.00 <sup>d</sup>	0.00±0.00 <sup>d</sup>	0.00±0.00 <sup>e</sup>
2-Infected non-treated (+ve control)	101.24±41.46ª	202.84±1.47 <sup>a</sup>	192.75±0.88ª
3-Infected and treated with tween 80 in drinking water	84.12±34.36 <sup>b</sup>	186.44±3.81ª	178.98±4.71ª
4-Infected treated with allicin oil on feed from 1 <sup>st</sup> day of age	52.90±21.712°	64.46±2.90 <sup>c</sup>	38.00±7.53°
5-Infected treated with diclazuril on feed from 1 <sup>st</sup> day of age	55.00±0.66 <sup>c</sup>	65.75±3.69°	47.02±19.31 <sup>b</sup>
6-Infected and treated with allicin oil in drinking water	80.82±32.99 <sup>b</sup>	78.48±4.37 <sup>b</sup>	33.22±1.22℃
7-Infected and treated with diclazuril in drinking water	80.34±32.81 <sup>b</sup>	76.18±4.41 <sup>b</sup>	25.22±3.30 <sup>cd</sup>
8-Infected and treated with allicin oil and diclazuril in drinking water	77.86±31.81 <sup>b</sup>	57.38±9.61°	18.06±2.62 <sup>d</sup>

Means with different superscripts letters are significantly different at (P < 0.05) level.

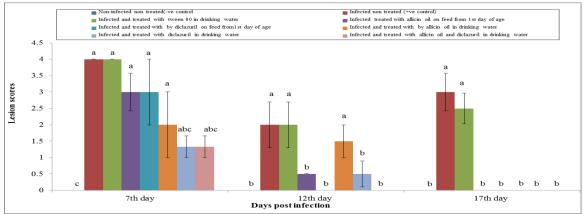

Means with different superscripts letters in the same columns are significantly different at (P <0.05) level.

Fig. (4): Effect of allicin oil and/or diclazuril on the lesion scores of broilers experimentally infected with caecal coccidiosis. The lesion scores were ranked from 0 (absence of lesions) to 4 (extremely severe lesions and dead chickens due to coccidiosis).

Table (2): Effect of allicin oil and/or diclazuril on the lesion scoring of broilers experimentally infected with caecal coccidiosis. (Mean  $\pm$  SE) (n=5)

Groups	Days post infection			
	7 <sup>th</sup> day	12 <sup>th</sup> day	17 <sup>th</sup> day	
1-Non-infected non-treated (- ve control)	0.00±0.00 <sup>c</sup>	0.0±0.00 <sup>b</sup>	0.0±0.00 <sup>b</sup>	
2-Infected non-treated (+ve control)	4.00±0.00 <sup>a</sup>	2.0±0.1 <sup>a</sup>	3.0±0.57ª	
3-Infected and treated with tween 80 in drinking water	4.00±0.00 <sup>a</sup>	2.0±0.11ª	2.5±0.47 <sup>a</sup>	
4-Infected treated with allicin oil on feed from 1 <sup>st</sup> day of age	3.00±0.57ª	0.5±0.00 <sup>b</sup>	0.0±0.00 <sup>b</sup>	
5-Infected treated with diclazuril on feed from 1 <sup>st</sup> day of age	3.00±.20 <sup>a</sup>	0.0±0.00 <sup>b</sup>	0.0±0.00 <sup>b</sup>	
6-Infected and treated with allicin oil in drinking water	2.00±.27 <sup>a</sup>	1.5±0.05ª	0.0±0.00 <sup>b</sup>	
7-Infected and treated with diclazuril in drinking water	1.33±0.33 <sup>abc</sup>	0.5±0.04 <sup>b</sup>	0.0±0.00 <sup>b</sup>	
8-Infected and treated with allicin oil and diclazuril in drinking water	1.33±0.33 <sup>abc</sup>	0.0±0.00 <sup>b</sup>	0.0±0.00 <sup>b</sup>	

Means with different superscripts letters are significantly different at (P < 0.05) level.

Effect on malondialdehyde concentration

On the 7<sup>th</sup> day post infection, Eimeria infection in the 2<sup>nd</sup> and 3<sup>rd</sup> groups induced a significant (p<0.05) caecal increase MDA in the concentration when compared with non-infected non-treated (negative control) group. Meanwhile, a significant (p<0.05) reduction of caecal MDA concentration was recorded in 4<sup>th</sup>, 5<sup>th</sup> and 6<sup>th</sup> groups (Fig. 6).

All treatment protocols of infected chicks showed a significant (p<0.05) decrease in the caecal MDA concentration when compared with the infected non-treated groups (2 and 3) on 12<sup>th</sup> and 17<sup>th</sup> days post infection.

The infected groups that treated either with diclazuril in drinking water or with allicin oil in drinking water for 5 successive days showed a significant (p<0.05) increase in the caecal MDA concentration when compared with the other treated groups on  $17^{\text{th}}$  day post infection (Fig. 6).

Effect on superoxide dismutase enzyme activity

*Eimeria* infection in 2<sup>nd</sup> and 3<sup>rd</sup> groups induced a significant (p<0.05) reduction in the caecal homogenate SOD when compared with non-infected non-treated (negative control) group. Meanwhile, all treatment protocols of *Eimeria* infected chicks induced a significant (p<0.05) increase in the caecal homogenate SOD when compared with infected non-treated groups (2 and 3) on 7<sup>th</sup>, 12<sup>th</sup> and 17<sup>th</sup> days post infection (Fig. 7).

On the 12<sup>th</sup> day post infection, there was non-significant difference in the caecal homogenate SOD between the infected groups that treated either with a combination of allicin oil and diclazuril in drinking water for 5 successive days or with allicin oil on feed from 1 st day of age. Treatment of the infected chicks with diclazuril in drinking water induced a significant (p<0.05) decrease in the caecal homogenate SOD when compared with the other treated groups on 17<sup>th</sup> day post infection.

On the 17<sup>th</sup> day post infection, there was a non-significant difference in the caecal homogenate SOD between the negative control group and the infected groups that treated with allicin oil on feed from 1<sup>st</sup> day of age (group 4), with diclazuril on feed from 1<sup>st</sup> day of age (group 5), with a combination of allicin oil and diclazuril in drinking water for 5 successive days (group 8).

#### Histopathological findings

The infected and treated group with allicin oil on feed from first day of age at 7<sup>th</sup> day post infection revealed mild pathological alteration of mucosal and sub mucosal surface of caecum compared to the infected groups and diclazuril prophylactic treated group, with marked reduction of the number of Eimeria stages inside the infected epithelium (Fig. 9A). Microscopically, few stages of coccidian parasite were observed as a necrotic material of the mucosal surface which confirmed the presence of oocysts and surrounded by lymphocytic infiltration and macrophage at 12<sup>th</sup> day post infection (Fig. 9B). The caecum villi were fairly normal and the enterocytes had a scanty degenerated and necrosed material of the oocytes with mild proliferation of lymphocytes and macrophages at 17<sup>th</sup> day post infection (Fig. 9C).

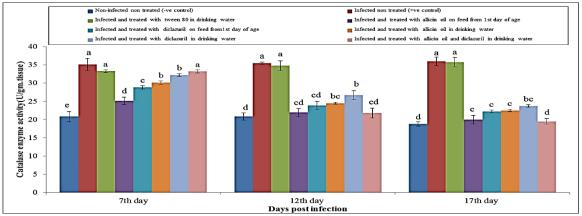

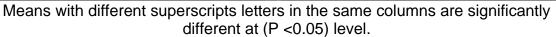

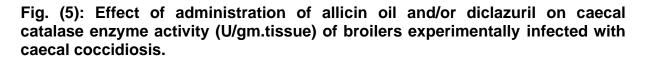

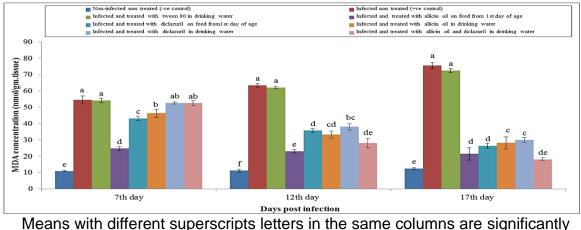

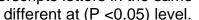

Fig. (6): Effect of administration of allicin oil and/or diclazuril on the caecal MDA concentration (nmol/gm.tissue) of broilers experimentally infected with caecal coccidiosis.

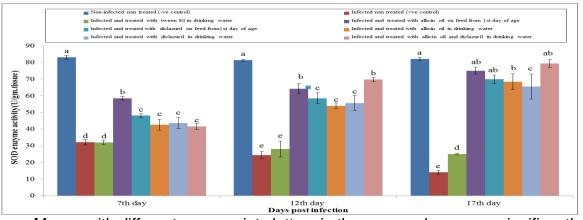

Means with different superscripts letters in the same columns are significantly different at (P <0.05) level.

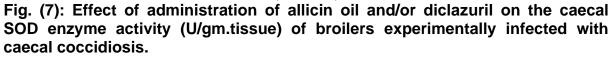

The infected and treated group with diclazuril on feed from 1<sup>st</sup> day of age, at 7<sup>th</sup> day post infection showed moderate replication of the coccidian parasite with degenerative changes and hyperplasia of the mucosal epithelium along with leukocytic infiltration with lymphocytes and macrophages (**Fig. 9D**). Microscopically, moderate hyperplasia of the intestinal villi with diffuse leukocytic infiltrations was seen.

Stages of the coccidian parasite were observed in the mucosa and sub at 12<sup>th</sup> mucosal surface dav post infection (Fig. 9E). Pronounced reduction in parasitic stages that infecting the epithelial cells which seen degenerated as materials in submusosa) was recorded. Moderate inflammatory reaction and mild degeneration of the villi was recorded (Fig. 9F).

The infected and treated group with allicin oil in drinking water, showed moderate pathological alteration of mucosal and submucosal surface of caecum, with reduction of the number of *Eimeria* stages inside the infected epithelium surrounded by leukocytic infiltrations (X400) at 12<sup>th</sup> day PI (**Fig. 9G**). While, at 17<sup>th</sup> day PI caecal section showing moderate lymphocytes and macrophages infiltrations with mild degeneration of villus epithelium (X400) (**Fig. 9H**).

The infected group treated with diclazuril in drinking water showed diffuse lymphocytes and macrophages infiltrations with limited replication of the coccidian parasite within the epithelial cells of villi extending to the crypts with degeneration and necrosis of the mucosal epithelium at 12<sup>th</sup> day PI (Fig. 9I). At 17<sup>th</sup> day PI, caecal section showed marked improvement of caecum with moderate lymphocytes and macrophages infiltrations (Fig. 9J). The infected and treated with allicin oil and diclazuril in drinking water at 12<sup>th</sup> day post infection Microscopically, the caecum revealed a few number of oocyst and necrotic material of the mucosal surface which confirms the presence of oocysts along with leukocytic infiltrations (Fig. 9K). At 17<sup>th</sup> day post infection, a fairly normal histology of mucosal surface of the caecum with complete absence of any developmental stage of the coccidian parasite. Mild leukocytic infiltration was seen (Fig. 9L).

## DISCUSSION

Each year, over 50 billion chickens are raised as a source of

meat, accounting for over one-third of protein food for humans (Quiroz-Castañeda Dantán-González, and 2015). Avian coccidiosis is characterized infectious as an protozoan disease caused by aut parasites of the genus Eimeria and Coccidia subclass (Gilbert et al., 2011). It has a significant negative economic impact on poultry by lowering productivity and performance, which has an influence on the poultry industry globally (Liu et al., 2013).

Coccidiosis is mainly controlled coccidiostats by prophylactic administrated in the feed (Daofeng et al., 2014). Because of the development of anti-coccidial resistance to the chemicals anti-coccidial feed additives and the potential harmful effects on human health, there is need to find out the safe alternatives for control of avian coccidiosis. Herbal remedies have been proposed for use in poultry diets due to their natural stimulation of immune system, improved growth performance, anticoccidial effects. and/or Plant extracts have been widely studied in the last decade and have been used to control avian coccidiosis and improve poultry performance all over the world (Silbergeld et al., 2008; Pop et al., 2019; Aljedaie and Al-Malki, 2020; Hartady et al., 2021).

Allicin (3-propene-2-enylsulfinyl sulfanyl propene-1-) is a sulfenic acid thioester, also known as allyl thiosulfinate. It is an oily, light yellow liquid with a distinct pungent odour (Borlinghaus et al., 2014). The main components of garlic that have antiprotozoal effects are allicin and organosulfides. Microbial cells are more impacted than animal cells because their thiol concentration is insufficient to balance off the thiol oxidation by allicin and allicin-derived compounds (**Reuter** et al., 1996).

All infected non-treated groups showed signs of infection on day five after infection, including decreased appetite, lethargy, depression, weight loss, and bloody tinged. The infected control group had a high mortality rate (20%), primarily during the first 4after infection. These 6 days symptoms could be explained by the fact that an infection develops when the host ingests sporulated oocysts. After ingestion, the microenvironment of the host digestive tract stimulates oocyst excystation in the gizzards, resulting in the release of sporozoites that invade and kill cells in the intestinal mucosa and begin the reproductive cell cycle. As a result, infected birds exhibit disease signs include decreased feed intake, bloody diarrhoea, and difficulty gaining weight (Gilbert et al., 2011). Infected chickens fed allicin oil or diclazuril showed milder symptoms with reddish droppings on the fifth day after infection, and the mortality rate was zero in these two groups. Our findings corroborated those of Habibi et al. (2014), who noted that the group receiving prophylactic diclazuril on feed had less severe bloody diarrhoea than other infected groups. These milder signs in these two groups could be attributed to allicin's anti-inflammatory activity as well as the anti-coccidial activity of diclazuril and allicin, which protected the chickens from coccidial infection.

alleviated coccidial symptoms, and reduced mortality. Garlic not only targets *Eimeria* parasites in hosts but also has anti-inflammatory effect, preserving host tissues by inhibiting parasite development in the host before oocysts are formed and released **(Dkhil et al., 2011)**.

In the current study, the birds' body weight and BWG significantly decreased after being infected with (1x10<sup>5</sup>) sporulated oocysts of the field strain of the Eimeria species on the 14<sup>th</sup> day of age. This decrease in body weight and BWG in the second and third groups could be attributed less feed consumption to and breakdown of the intestinal integrity as an absorptive membrane, which would result in much less effective nutrient digestion and feed utilization (Morris et al., 2007 and Walk et al., 2011). These results agreed with Conway et al. (1993) and Choi et al. (2021) who attributed these results to the deleterious effect of Eimeria parasite, which invades the intestine of the chicken and retards its intestinal function.

In the current study, it was found that using allicin oil as a preventative measure on feed beginning on the first day of age or as a curative measure in drinking water after infection for 5 consecutive days significantly increased body weight and BWG compared to those observed in the positive control group and negative control group. These results were confirmed by Demir et al. (2003) and Elagib et al. (2013). On the other hand, Onibi et al. (2009) and Fadlalla et al. (2010) reported that garlic powder had no significant effect on the BWG and FCR of birds. Our findings could be explained by the fact that garlic's active ingredient, allicin, increases the growth and improves feed conversion ratio by increasing the height of villus of small intestine and absorption activation of process (Tollba and Hassan, 2003). Moreover, allicin in garlic promotes the performance of the intestinal flora, which improves digestion and energy utilisation, resulting in increased growth (Pourali et al., 2010). Additionally, Ramakrishna Rao et al. (2003) also suggested that garlic supplementation improves nutritional absorption by enhancing the activity of pancreatic enzymes.

Diclazuril was used as а prophylactic agent on the feed starting on the first day of age or as a curative agent in the drinking water after infection for 5 consecutive days. This treatment significantly increased body weight and BWG compared to the infected control group and noninfected control group. These results may be attributed to the increased feed consumption rate and the anticoccidial effect of diclazuril. Likewise, El-Banna et al. (2005) demonstrated that adding diclazuril to broiler chicken drinking water infected with mixed Eimeria species increased BWG and survival rates.

Treatment the groups with allicin oil on the ration from 1<sup>st</sup> day of age or in the drinking water post infection for 5 successive days significantly decreased the lesion scores and the oocysts shedding and these results confirmed by the histopathological findings of allicin oil prophylactically medicated group which revealed a mild non-specific immunostimulant effect expressed as a few stage of *Eimeria* with mild proliferation of lymphocyte and macrophage and the caecum villi appeared fairly normal. Our findings were in harmony with those of **Włosek and Świątkiewicz (2012)** and **Ali et al. (2019)**.

These findings may be attributed to the fact that garlic, like most anti-coccidial drugs, inhibits parasite development in the host before oocysts are formed and released, and that garlic not only targets Eimeria parasites in hosts, but also exhibits anti-inflammatory activity, protecting host tissues (Dkhil et al., 2011). Also, the possibility of the effect of phenolic compounds in garlic extract interacting with cytoplasmic membranes and changing their cation permeability, resulting in impairment of critical processes in Eimeria cells and, eventually, their death (Sikkema et al., 1995).

The use of diclazuril on the feed in drinking water induced a or significant decrease in lesion scoring and oocysts output in our study and results supported these bv the histopathological findings of the prophylactically medicated diclazuril which showed group moderate replication of the coccidian parasite with degenerative changes and hyperplasia of the mucosal epithelium along with leukocytic infiltration with lymphocytes and macrophages. These results were attributed to

diclazuril's capacity to destroy all intracellular developmental stages of the sexual and asexual cycles of E. tenella, the asexual later shizonts of E. acervulina, and the gametocytes and sexual zygote of E. brunetti (Brander et al., 1991). In addition, diclazuril solution produced а noticeable activity in interrupting the cycle of coccidial development within the treated birds, especially when applied on the day of the first blood appearance in the bird faeces (EI-Banna et al., 2005; El-Dakhly et al., 2006) and this explains the histopathological findings of the infected treated group with diclazuril

in drinking water for 5 successive days caecum section which showed a limited replication of the coccidian parasite within the epithelial cells of villi extending to the crypts with degeneration and necrosis of the mucosal epithelium, diffuse leukocytic infiltration with lymphocytes and Our macrophages. results are matched with Tian et al. (2014) who stated that the diclazuril alleviated the damage of caecum induced by E. tenella and was lethal against all endogenous developmental stages of E. tenella (both sexual & asexual stages) and therefore, oocysts shedding were completely stopped.

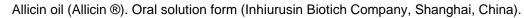

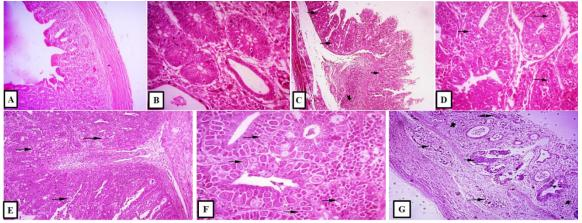

Fig. (8): A. Caecal section of broiler chicks of negative control group showing normally arranged coiled villi with normal intact enterocytes (X200). B. Higher magnification of caecum of broiler chicks of negative control group. (X400). C. Caecal section of broiler chicks of positive control group, 7<sup>th</sup> day PI showing severe hyperplasia of villi, diffuse leukocytic infiltrations (starstick) and different developmental stages of Eimeria (arrows) (X200). D. Caecal section of higher magnification showing the high infection of the enterocytes (arrows) (X 400). E. Caecal section of broiler chicks of positive control group, 12<sup>th</sup> day PI showing severe diffuse hyperplasia of villi and numerous stages of the coccidian parasite inside the enterocytes and near crypts (arrows) and diffuse leukocytic infiltration (lymphocytes and macrophages) (X 200). F. Caecal section of higher magnification of Fig. (E), 12<sup>th</sup> day PI showing the high infection of the enterocytes (arrows) (X 400). G. Caecal section of broiler chicks of positive control group, 17<sup>th</sup> day PI showing severe atrophy, degeneration and necrosis of villi, leukocytic infiltrations (starstick) and numerous stages of the coccidian parasite inside the enterocytes and submucosa (arrows) (X 200).

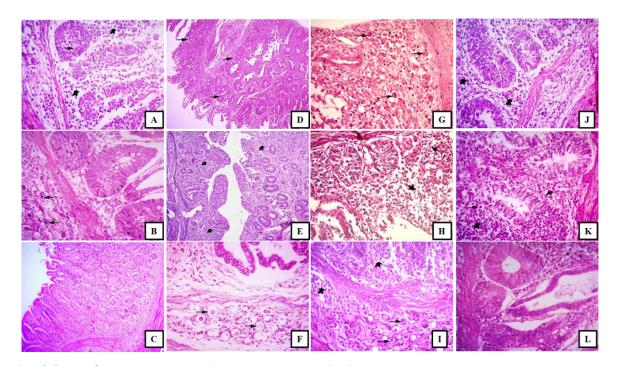

Fig. (9): A. Caecal section of broiler chicks of infected group treated with allicin oil on feed (Group 4), 7<sup>th</sup> day PI showing moderate lymphocytes and macrophages infiltrations with a few number of the parasitic stages (X400). B. Caecal section of Group 4, 12<sup>th</sup> day PI showing a few number of degenerated stages of the coccidian parasite (X400). **C.** Caecal section of Group 4, 17<sup>th</sup> day PI showing a fairly normal caecum with mild inflammatory cells infiltrations. (X200). D. Caecal section of broiler chicks of infected group treated with diclazuril on feed (Group 5), 7th day PI showing many stages of the coccidian parasite inside the hyperplastic villi (X200). E. Caecal section of Group 5, 12<sup>th</sup> day PI showing diffuse infiltration with lymphocytes and macrophages with reduction of the parasitic stages (X200). F. Caecal section of Group 5, 17<sup>th</sup> day PI showing few numbers of the parasitic stages in the lamina propria and submucosa. (X400). **G.** Caecal section of broiler chicks of infected group treated with allicin oil in drinking water (Group 6), showed moderate pathological alteration of mucosal and submucosal surface of caecum, with reduction of the number of Eimeria stages inside the infected epithelium surrounded by leukocytic infiltrations (X400) at 12<sup>th</sup> day PI. H. Caecal section of Group 6, 17<sup>th</sup> day PI showing moderate lymphocytes and macrophages infiltrations with mild degeneration of villus epithelium. (X400). I. Caecal section of broiler chicks of infected group treated with diclazuril in drinking water (Group 7), 12<sup>th</sup> day PI showing diffuse lymphocytes and macrophages infiltrations with moderate number of the parasitic stages in lamina propria and submucosa (X400). J. Caecal section of Group 7, 17th day PI showing marked improvement of caecum with moderate lymphocytes and macrophages infiltrations. (X400). K. Caecal section of broiler chicks of infected group treated with allicin oil and diclazuril in drinking water (Group 8), 12th day PI showing mild to moderate leukocytic infiltrations with minimal or scanty number of the parasitic stages (X400). L. Caecal section of Group 8, 17<sup>th</sup> day PI showing nearly normal villus structure of the caecum with absence of Eimeria stages. (X400). Arrows (Eimeria stages), starstick (lymphocytes and macrophages infiltrations).

Due to the anti-coccidial activity of allicin and diclazuril, all treatment protocols improved the lesion scoring in infected group treated either with diclazuril or allicin oil. The superior improvement of growth performance, lesion scoring and oocysts shedding and confirmed with histopathological findings which recorded in the infected treated concurrently group with diclazuril and allicin oil which appeared as fairly normal histology of mucosal surface of the caecum with a complete absence of any developmental stage of the coccidian parasite and mild leukocytic infiltration may be attributed to the synergistic action of the combination between the two substances.

Regarding to the results of oxidant/antioxidant status of caecal tissue in experimentally infected group with field strain of Eimeria species, significant decrease was detected in SOD enzyme and significant increase CAT enzyme in and MDA concentration along the experimental period when compared with the negative control group. These results were in accordance with Koinarski et al. (2005) who reported that increase of MDA concentration and the marked reduction of the SOD activity in E. acervulina infected birds indicated the occurrence of an oxidative stress due to infection and the impairment of antioxidant/pro-oxidant equilibrium in favor of pro-oxidants. On the other hand, Wang et al. (2008) and Jafari et al. (2012) didn't observed a significant decrease in SOD activity when broiler chicks were infected with

the greatest dose of  $1 \times 10^5$  oocysts of *E. tenella.* 

The CAT enzyme activity and MDA concentration were decreased significantly in the infected groups after receiving allicin oil on ration starting on the first day of life or in the drinking water for 5 consecutive days following infection. Our results were consistent with those of **Pourali et al. (2014)** who found that adding garlic to the diet decreased MDA concentration by 30% compared to *Eimeria* infected birds fed with the basal diet.

Owing to the anti-inflammatory and anti-oxidant effect of allicin and the direct anti-coccidial effect of diclazuril; the infected group treated concurrently with diclazuril and allicin oil in drinking water for 5 successive days post infection showed the superior improvement of oxidant/antioxidant status of caecal tissues.

# CONCLUSION

Based on the results of the current study it could be concluded that allicin oil has an anti-coccidial effect as it reduced the lesion severity and the shedding. Concurrent oocysts administration of diclazuril plus allicin oil in drinking water resulted in superior improvement of oxidant/antioxidant status of caecal tissues, as well as lower lesion scores and oocyst shedding. confirmed as by histopathological findings of caecal tissues. Allicin can be recommended to be used as а potential natural anti-coccidial complementary in side broilers to avoid effects of chemicals anti-coccidial drugs such as anti-coccidial residues and resistance.

## REFERENCES

Aebi, H. (1984): Catalase in Vitro. Methods Enzymol., 105: 121-126. DOI: <u>http://dx.doi.org/10.1016/S0076-</u> 6879(84)05016-3

 Agarwal, K.C. (1996):
 Therapeutic

 actions of garlic constituents. Med. Res.
 Rev.,
 16(1):
 111-124.

 DOI:
 10.1002/(SICI)10981128(199601)
 16:1<111::AID-MED4>3.0.CO;2-5

Ali, M.; Chand, N.; Khan, R.U.; Naz, S. and Gul, S. (2019): Anticoccidial effect of garlic (*Allium sativum*) and ginger (*Zingiber officinale*) against experimentally induced coccidiosis in broiler chickens. J. Appl. Anim. Res., 47(1): 79-84.

Aljedaie, M.M. and Al-Malki, E.S. (2020): Anticoccidial activities of *Salvadora persica*(arak), *Zingiber officinale* (ginger) and *Curcuma longa* (turmeric) extracts on the control of chicken coccidiosis. J. King Saud Univ. Sci., 32(6): 2810-2817. DOI: <u>https://doi.org/10.1016/j.jksus.202</u> 0.07.002.

Arczewska-Włosek, A. and Świątkiewicz, S. (2015): The efficacy of selected feed additives in the prevention of broiler chicken coccidiosis under natural exposure to *Eimeria* spp. Ann. Anim. Sci., 15(3): 725-735.

DOI: <u>https://doi.org/10.1515/aoas-</u> 2015-0026

Bogosavljevic-Boskovic,S.;Mitrovic, S.; Djokovic, R.; Doskovic,V. and Djermanovic,V. (2010):Chemical composition of chicken meatproduced in extensive indoor and free

range rearing systems, Afr. J. Biotechnol., 9(53): 9069–9075.

Borlinghaus, J., Albrecht, F., Gruhlke, M.C., Nwachukwu, I.D. and Slusarenko, A.J. (2014): Allicin: chemistry and biological properties. Molecules, 19(8): 12591-618. doi: 10.3390/molecules190812591.

**Brander, G.C.; Pugh, D.M.; Bywater, R.J. and Jenkins, W.L. (1991):** Veterinary Applied Pharmacology and Therapeutic, 5th ed. Bailliere Tindall, London, pp. 552.

Choi, J., Ko, H., Tompkins, Y.H., P.Y., Lourenco, Teng, J.M., Callaway. T.R. and Kim, W.K. (2021): Effects of Eimeria tenella infection on key parameters for feed efficiency in chickens. Animals broiler (Basel). 11(12): 3428. doi: 10.3390/ani11123428.

**Conway, D.P. and Mackenzie, M.E.** (1991): Poultry coccidiosis. Diagnostic and testing procedures. 3<sup>rd</sup> Ed, Black well Publishing Professional, Ames, lowa (USA): 17-40.

**Conway, D.P.; Sasai, K.; Gaafar, S.M. and Smothers, C.D. (1993):** Effect of different levels of oocyst inoculation of *Eimeria acervulina, Eimeria tenella* and *Eimeria maxima* on plasma constituents, PCV, lesion scores and performance in chickens. Avian Dis., 37(1): 118-123.

Dalloul, R.A. and Lillehoj, H.S. (2005): Recent advances in immunomodulation and vaccination strategies against coccidiosis. Avian Dis., 49(1): 1-8. DOI: <u>10.1637/7306-</u> <u>11150R</u> Daofeng, Q.; Wenxiu, M.; Yongmeng, Y. and Jianzhong, H. (2014): Effect of dinitolmide intercalated into montmorillonite on *Eimeria tenella* infection in chickens. Parasitol. Res., 113(3): 1233–1238. Doi: 10.1007/s00436-014-3762-7.

Demir, E.; Sarica, S.; Ozcan, M.A. and Suicmez, M. (2003): The use of natural feed additives as alternatives for an antibiotic growth Promoter in broiler diets. Br. J. Poultry Sci., 44: 44-45.

Dkhil, M.A.; Abdel-Baki, A.S.; Wunderlich, F.; Sies, H.; Al-Quraishy, S. (2011): Anticoccidial and antiinflammatory activity of garlic in murine *Eimeria papillata* infections. Vet. Parasitol., 175(1-2): 66-72. doi: 10.1016/j.vetpar.2010.09.009.

**Duncan, D.B. (1955):** Multiple range and multiple F tests. Biometrics, 11(1):1-42.

DOI: https://doi.org/10.2307/3001478

Elagib, H.A.A.; El-Amin, W.I.A.; Elamin, K.M. and Malik, H.E.E. (2013): Effect of dietary garlic (*Allium sativum*) supplementation as feed additive on broiler performance and blood profile. J. Anim. Sci .Ad., 3(2): 58-64 DOI:

10.5455/jasa.20130219104029.

El-Banna, H.A.; El-Bahy, M.M.; El-Zorba, H.Y. and El-Hady, M. (2005): Anticoccidial efficacy of drinking water soluble diclazuril on experimental and field coccidiosis in broiler chickens. J. Vet. Med. A. Physiol. Pathol. Clin. Med., 52(6): 287-91. Doi: 10.1111/j.1439-0442.2005.00727.x.

El-Dakhly, K.H.M.; El-Sawah, A.A.; Shalaby, A.A. and El-Nesr, K.H.A. (2006): The efficacy of Lactobacillus acidophilus and/or diclazuril for inhibition and control of *Eimeria tenella* infection in balady chicks. Kafr El-Sheikh Vet. Med. J., 4(1): 1-18. DOI: 10.21608/KVMJ.2006.109296.

Fadlalla, I.M.T.; Mohammed, B.H andBakhiet, A.O (2010): Effect of feedinggarlic on the performance andimmunity of broilers. Asian J. PoultSci.,4(4):182-189.DOI: 10.3923/ajpsaj.2010.182.189

Faostat, (2014): Livestock poultry production.

Gilbert, E.R.; Cox, C.M., Williams, P.M., McElroy, A.P., Dalloul, R.A., Ray, W.K., Barri, A., Emmerson, D.A., Wong, E.A. and Webb, K.E. Jr. (2011): *Eimeria* species and genetic background influence the serum protein profile of broilers with coccidiosis. PLoS ONE, 6(1): e14636. Doi: 10.1371/journal.pone.0014636.

Habibi, H.; Firouzi, S.; Nili, H.; Asadi, M.R.S.L. and Daneshi, S. (2014): Anti coccidial effects of herbal extracts on *Eimeria tenella* infection in broiler chickens: in-vitro and in-vivo study. J. Paras. Dis., 40(2): 401-407.DOI 10.1007/s.12639-014-0517-4.

Hartady, T.; Syamsunarno, M.R.A.A.; Priosoeryanto, B.P.; Jasni, S. and Balia, R.L. (2021): Review of herbal medicine works in the avian species. Vet World, 14(11): 2889-2906. Doi: 10.14202/vetworld.2021.2889-2906.

Jafari, R.A.; Rezvan, K.; Shahriyari, A.; Farzad, A. and Hossein H. (2012): Effect of dietary vitamin E on *Eimeria tenella*-induced oxidative stress in broiler chickens. Afr. J. Biotechnol., 11(38): 9265-9269. DOI: 10.5897/AJB11.3207.

Johnson, G. and Reid, W.M. (1970): Anticoccidial drugs: Lesion scoring techniques in battery and floor pen experiments with chickens. Exp. Parasitol., 28(1): 30-36. DOI: <u>https://doi.org/10.1016/0014-</u> 4894(70)90063-9.

Koinarski, V.; Georgieva, N.; Gadjeva, V. and Petkov, P. (2005): Antioxidant status of broiler chickens, infected with *Eimeria acervulina*. Revue Méd. Vét., 156(10): 498-502.

Lawson, L.D. and Bauer, R. (1998): Garlic: A review of its medicinal effects and indicated active compounds. In: Phytomedicines of Europe, ACB Symposium Series 691, (Lawson, L.D. & Bauer, R., eds.), American Chemical Society, Washington, DC. pp. 176-209.

Liu, Y.; Zheng, J.; Li, J.; Gong, P. and Zhang, X. (2013): Protective immunity induced by a DNA vaccine encoding *Eimeria* tenella rhomboidagainst homologous challenge. Parasitol. Res., 112(1): 251–257. DOI: 10.1007/s00436-012-3132-2.

**Luna, L.G. (1968)** Manual of histologic staining methods of the Armed Forces Institute of Pathology. 3<sup>rd</sup> Ed, Blakiston Division, McGraw-Hill, New York.

Min, W.; Dalloul, R.A. and Lillehoj, H.S. (2004): Application of biotechnological tools for coccidian vaccine development. J. Vet. Sci., 5 (4): 279–288.

Mishra, G.; Singh, P.; Verma, R.; Kumar, S.; Saurabh, S.; Jha, K. and Khosa, R.L. (2011): Traditional Uses, Phytochemistry and Pharmacological Properties of *Moringa Oleifera* plant: An overview. Der Pharmacia Lettre 3(2): 141-164.

Morris, G.M.; Woods, W.G.; Richards, D.G. and Gasser, R.B. Investigating (2007): а persistent coccidiosis problem on a commercial broiler-breeder farm utilising PCRcoupled capillary electrophoresis. Parasitol. Res., 101(3): 583-589. DOI: 10.1007/s00436-007-0516-9

Nishikimi, M., Appaji, N. and Yagi, K. (1972): The occurrence of superoxide anion in the reaction of reduced phenazine methosulfate and molecular oxygen. Biochem. Biophys. Res. Commun., 46(2): 849-54. Doi: 10.1016/s0006-291x(72)80218-3.

Oluyemi, J.A. and Roberts, F.A. (2000): Poultry Production in warm wet climates. 2<sup>nd</sup> Ed., spectrum books, Ibadan, Nigeria, ISBN: 9789780290979, (200) Pages:190.

Onibi, G.E.; Adebisi, O.E; Fajemisin A.N. and Adeyunji, V.A. (2009): Response of broiler chickens in terms of performance and meat quality to garlic (*Allium Sativum*) supplementation. Afr. J. Agric. Res., 4 (5): 511-517.

**Pirali-kheirabadi, K.; Zamani-Moghadam, A.; Abdi, F. and Bahonar, A.R. (2008):** The effect of administration of anti-coccidial drugs on oocyst shedding and performance in experimental coccidiosis in broiler chickens. Int. J. Vet. Res., 2: 67-73.

Pop, L.M.; Varga, E.; Coroian, M.; Nedişan, M.E.; Mircean, V.; Dumitrache, M.O.; Farczádi, L.; Fülöp, I.; Croitor, M.D.; Fazakas, M. and Györke, A. (2019): Efficacy of a commercial herbal formula in chicken experimental coccidiosis. Parasites Vectors, 12: 343. DOI: https://doi.org/10.1186/s13071-019-3595-4

Pourali, M.; Kermanshahi, H.; Golian, A.; Razmi, G.R. and Soukhtanloo, M. (2014): Antioxidant and anticoccidial effects of garlic powder and sulfur amino acids on *Eimeria* infected and uninfected broiler chickens. Iran. J. Vet. Res., 15(3): 227-232.

Quiroz-Castañeda, R.E. and Dantán-<br/>González, E. (2015): Control of avian<br/>coccidiosis: future and present natural<br/>alternatives. Biomed. Res. Int., 2015,<br/>Article ID 430610.DOI: 10.1155/2015/430610

Ramakrishna Rao, R.; Platel, K. and<br/>Srinivasan, K. (2003): In-vitroinfluence of species and spice active<br/>principles on digestive enzymes of rat<br/>pancreas and small intestine. Nahrung<br/>47: 408-412. Doi:<br/>10.1002/FOOD.200390091.

Reuter, H.D.; Koch, H.P. and Lawson, L.D. (1996): Therapeutic effects and applications of garlic and its preparations. In: Lawson, LD. and Koch HP, Eds., Garlic: The science and therapeutic application of *Allium sativum L*. and related species, 2<sup>nd</sup> Edition, Williams and Wilkins, Baltimore: 135-21.

Satoh, K. (1978): Serum lipid peroxide in cerebrovascular disorders determined by a new colorimetric method. Clinica Chimica Acta, 90(1): 37-43.

DOI: <u>https://doi.org/10.1016/0009-8981(78)90081-5</u>

Shirley, M.W. (1995): *Eimeria* species and strain of chickens, in Guidelines on Techniques in Coccidiosis, J. Eckert, R. Braun, M.W. Shirley, P. Coudert (Eds.), Cost 89/820. Biotechnology., The Research European Commission, Luxembourg pp.1–24.

Sikkema, J.; Bont, J.A.M. and Poolman, B. (1995): Mechanisms of membrane toxicity of hydrocarbons. Microbiol. Rev., 59: 201–222. DOI: 10.1128/mr.59.2.201-222.1995.

Silbergeld, E.; Graham, J. and Price, L. (2008): Industrial food animal production, antimicrobial resistance, and human health. Annu Rev Public Health, 29: 151-69. DOI: 10.1146/annurev.publhealth.29.020907 .090904.

**Soulsby, E.J.L. (1982):** Helminths arthropods and protozoa of domesticated animals. 7<sup>th</sup> Ed., Bailliere Tindall, London, UK, pp: 573-574.

Thienpont, D.; Rochette, F. and Vanparijs, O.F.J. (1979): Diagnosing helminthiasis through coprological examination. Janssen Research Foundation, Beerse, Belgium pp: 34-36.

Tollba, A.A.H. and Hassan, M.S.H. (2003): Using some natural additives to improve physiological and productive performance of broiler under chicks high temperature conditions. Black cumin (Nigella sativa) or garlic (Allium sativum). Poult. Sci., 23: 327-340.

Walk, C.L.; Cowieson, A.J.; Remus, J.C.; Novak, C.L. and McElroy A.P. (2011): Effects of dietary enzymes on performance and intestinal goblet cell number of broilers exposed to a live coccidia oocyst vaccine. Poultry Sci., 90(1): 91-98. DOI: 10.3382/ps.2010-00760.

Wang, M.L.; Suo, X.; Gu, J.H.; Zhang, W.W.; Fang, Q. and Wang, X. (2008): Influence of grape seed proanthocyanidin extract in broiler chickens: effect on chicken coccidiosis and antioxidant status. Poult. Sci., 87(11): 2273-2280. DOI: 10.3382/ps.2008-00077.

Weber, N.D.; Andersen, D.O.; North, J.A.; Murray, B.K.; Lawson, L.D. and Hughes, B.G. (1992): In-vitro virucidal effects of *Allium sativum* (garlic) extract and compounds, Planta Med., 58(5): 417-423. DOI: 10.1055/s-2006-961504 Williams, R.B. (2002): Anticoccidial vaccines for broiler chickens: Pathways to success. Avian Pathol., 31(4): 317–353. DOI: 10.1080/03079450220148988

Włosek, A.A. and Swiatkiewicz, S. (2012): The effect of a dietary herbal extract blend on the performance of broilers challenged with *Eimeria* oocysts. J. Animal Feed Sci., 21: 133–142.

Youn, H.J. and Noh, J.W. (2001): Screening of the anticoccidial effects of herbal extracts against *Eimeria tenella*. Vet. Parasitol., 96(4): 257–263. DOI: 10.1016/s0304-4017(01)00385-5

#### الملخص العربى

فعالية زيت الأليسين والديكلازوريل على دجاج التسمين: تأثيره على كوكسيديا الأعور وحالة مضادات الأعور وحالة مضادات الأكسدة في أنسجة الأعور

د/ أمانى محمد عبد الغنى\*<sup>1</sup>, ا.د/ حسنى عبد الفضيل ابراهيم<sup>2</sup> ,ط.ب/ سماح وجدى محمد حسن<sup>2</sup> ,

أ.د/ عزه أحمد عبد الغفار جلال<sup>2</sup>

قسم الطفيليات - كلية الطب البيطرى-جامعة الزقازيق<sup>1</sup>, قسم الفار ماكولوجيا- كلية الطب البيطرى-جامعة الزقازيق<sup>2</sup>

أجريت هذه الدراسة لتقييم مدى كفاءة زيت الأليسين منفردا أو مع الديكلازوريل كمضاد للكوكسيديا على الكوكسيديا الأعورية فى دجاج التسمين من خلال دراسة تأثير هما على معدلات الوفاة ومعدلات النمو مثل : (وزن الجسم الحى - الوزن المكتسب) وعلى متوسط الإصابة بالأفات التشريحية وعدد الكبيسات لكل جرام من زرق الطيور وعلى الإنزيمات المضادة للأكسدة والتغيرات المرضية الهستوباتولوجية. تم تقسيم عدد 160 كتكوت فى عمريوما واحدا من نوع كب إلى 8 مجموعات متساوية (20 لكل مجموعة). المجموعة الأولى (الضابطة): غير معداة وغير معالجة. نوع كب إلى 8 مجموعات متساوية (20 لكل مجموعة). المجموعة الأولى (الضابطة): غير معداة وغير معالجة. المجموعة الثانية: معداة وغير معالجة (تم إجراء العدوى بعترة حقلية من البويضات المتحوصلة من الأيميريا عن طريق الفم فى اليوم الرابع عشر بتركيز 1×20 حويصلة لكل 1 ملى). المجموعة الأولى (الضابطة): غير معداة وغير معالجة. الفم فى اليوم الرابع عشر بتركيز 1×20 حويصلة لكل 1 ملى). المجموعة الأولى والمدة من الأيميريا عن طريق الفم فى اليوم الرابع عشر بتركيز 1×20 حويصلة لكل 1 ملى). المجموعة الثالثة: معداة ومعالجة بزيت الأليسين على العلوى بعترة حقلية من البويضات المتحوصلة من الأيميريا عن طريق الموم الي فى ماء الشرب من اليوم الاول لظهور الإسهال المدم (عمر 21 يوم) ولمدة 5 أيام متواصلة. المجموعة الرابعة: معداة ومعالجة بزيت الأليسين على العليقة بجرعة 100 مر 21 يوم) ولمدة 5 أيام متواصلة. المجموعة الرابعة: معداة ومعالجة بزيت الأليسين على العليقة بجرعة 30 سم/ طن العلف بداية من عمر يوم. المجموعة المرابعة معدا ومر 100 لتر فى ماء الشرب من أول يوم من ظهور الإسهال المدم (عمر 21 يوم) ولمدة 5 أيام متواصلة. معداة ومعالجة بزيت الأليسين على العليقة بجرعة 300 ممار طر قمن عمر إعرائيم مار الع معمر عمر 100 لتر فى ماء الشرب من أول يوم من ظهور الإسهال المدم (عمر 21 يوم) ولمدة 5 أيام متواصلة. محموعة الماسة: معداة ومعالجة بالايسين بحرعة 100 لتر فى ماء الشرب من أول يوم من ظهور الإسهال المدم (عمر 21 يوم) ولمدة 5 أيام متواصلة. المجموعة الليون بداية معدا ومعالجة بالأليسين والديكلازوريل أول يوم من ظهور الإسهال المدمم (عمر 21 يوم) ولمدة 5 أيام متواصلة. المجموعة الشرب من أول يوم ما الهو راسي فى ماء الشرب مان أول يوم ما موار الإسي مان المر ما أول يوم ما أول مع ماء المو

ونستخلص من النتائج أن زيت الأليسين له تأثير مضاد للكوكسيديا حيث أنه يقلل من متوسط الإصابة بالآفات التشريحية ويقلل من عدد الكييسات المتحوصلة لكل جرام من زرق الطيور للأيميريا. أدى الإعطاء المتزامن للديكلازوريل بالإضافة إلى زيت الأليسين في مياه الشرب إلى تحسن كبير في حالة الأكسدة / مضادات الأكسدة في أنسجة الأعور ، فضلاً عن انخفاض متوسط الإصابة بالآفات التشريحية ويقلل من عدد الكييسات المتحوصلة لكل جرام من زرق الطيور للأيميريا ، كما أكدت النتائج المرضية للأنسجة. يمكن أن يوصى باستخدام الأليسين كمضاد طبيعي تكميلي محتمل في الفروج لتجنب الآثار الجانبية للمواد الكيميائية والأدوية المضادة للكوكسيديا مثل بقل ومقاومة مضادات الكوكسيديا.